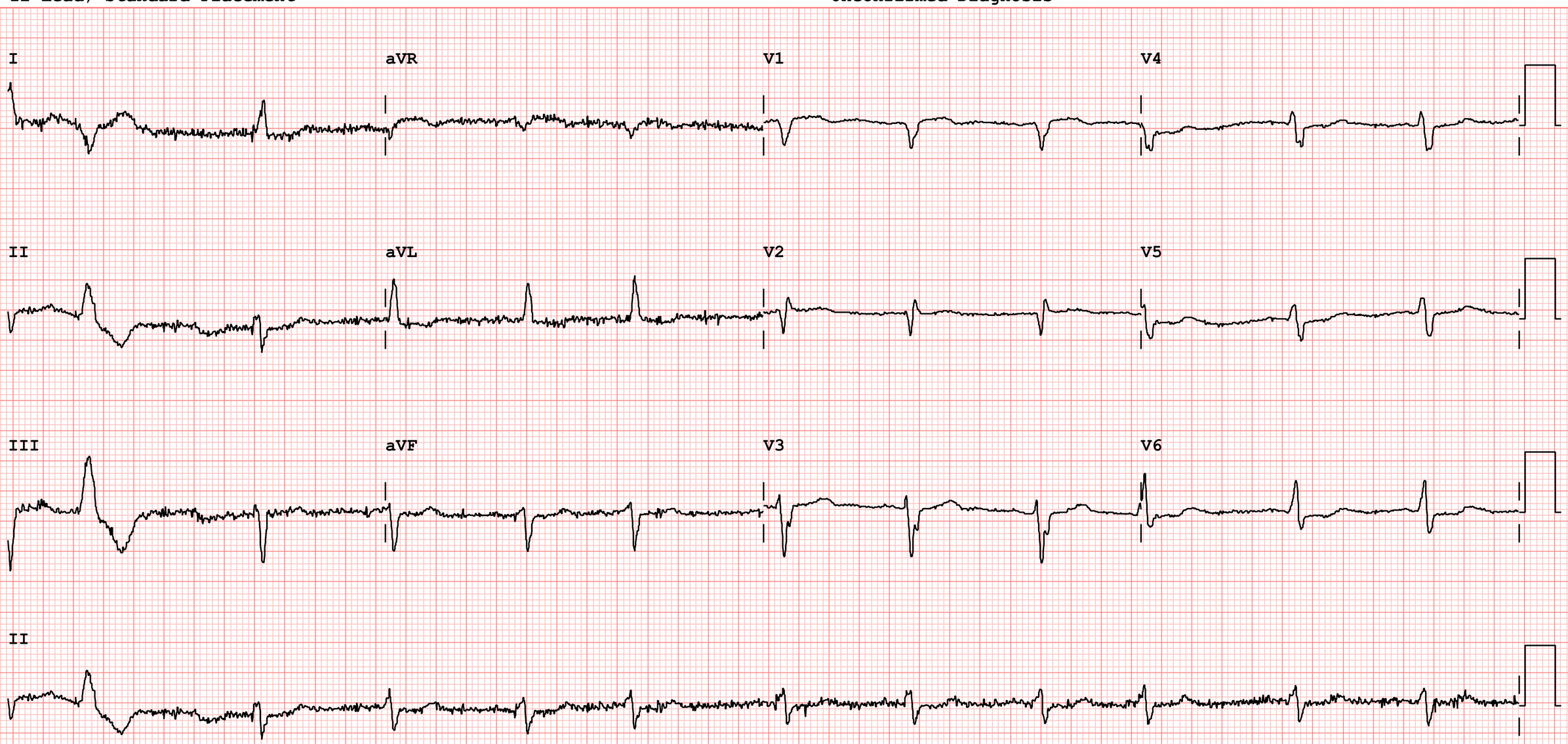
DHATTAIAH SHARMA 24/08/2024 15:55:25

93 Years Male SRINIVASA HEART CENTRE,HNK,WGL.

Rate	69	. SINUS RHYTHM	normal P axis, V-rate 50- 99
RR	870	. ATRIAL PREMATURE COMPLEXES	SV complexes w/ short R-R intvls
PR	151	. SINUS PAUSE	long R-R interval, normal QRSd
QRSD	116	. INCOMPLETE LEFT BUNDLE BRANCH BLOCK	QRSd>110mS, terminal axis(-90,-1)
QT	390	. ANTERIOR Q WAVES, POSSIBLY DUE TO ILBBB	Q >30mS, V1 V2 & ILBBB
QTcB	418	. BASELINE WANDER IN LEAD(S) V4	
QTcF	409		
--AXIS--			
P	0		
QRS	-37		
T	40		

- ABNORMAL ECG -

12 Lead; Standard Placement Unconfirmed Diagnosis



Device: Speed: 25 mm/sec Limb: 10 mm/mV Chest: 10.0 mm/mV F 60~ 0.15-150 Hz 100B CL P?